

# Case report

RealAligner

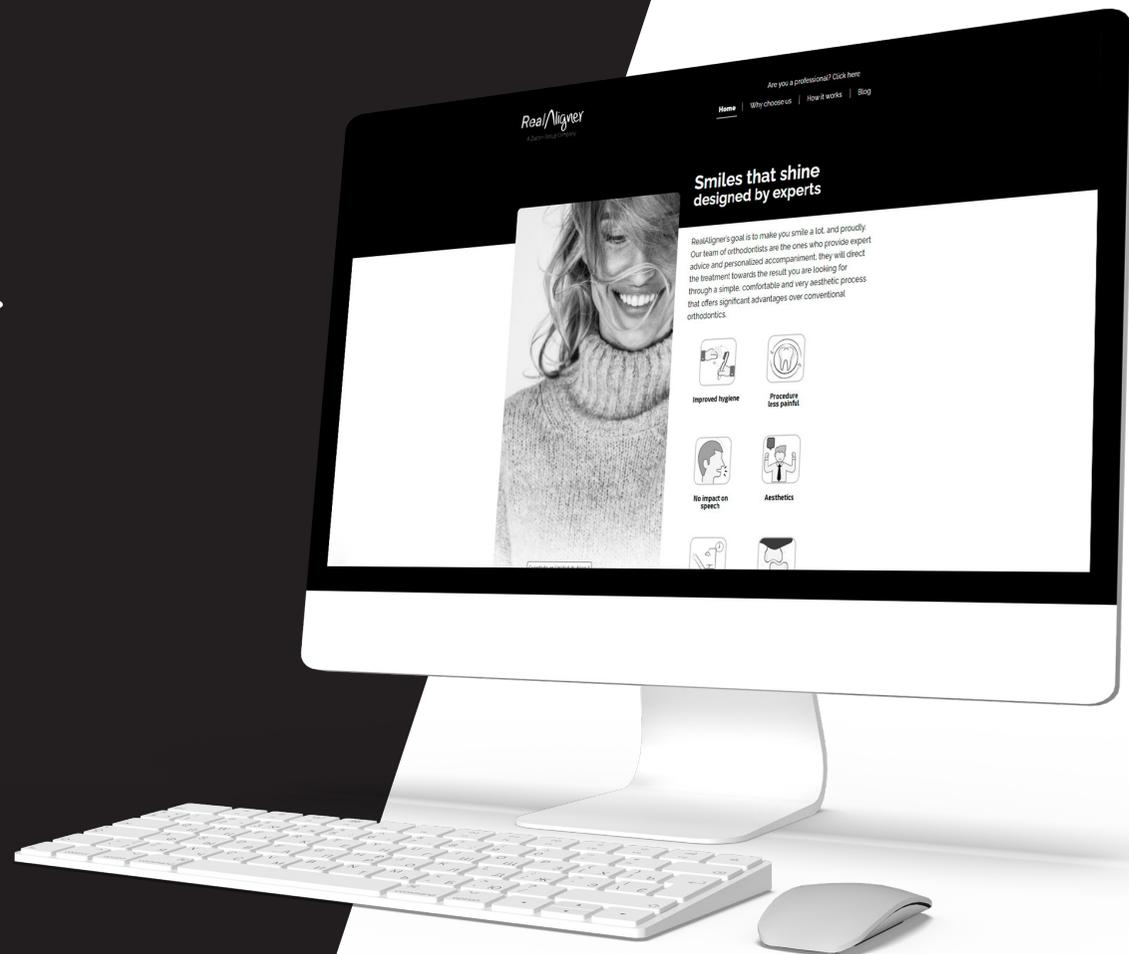

# X-rays

Lateral view of skull

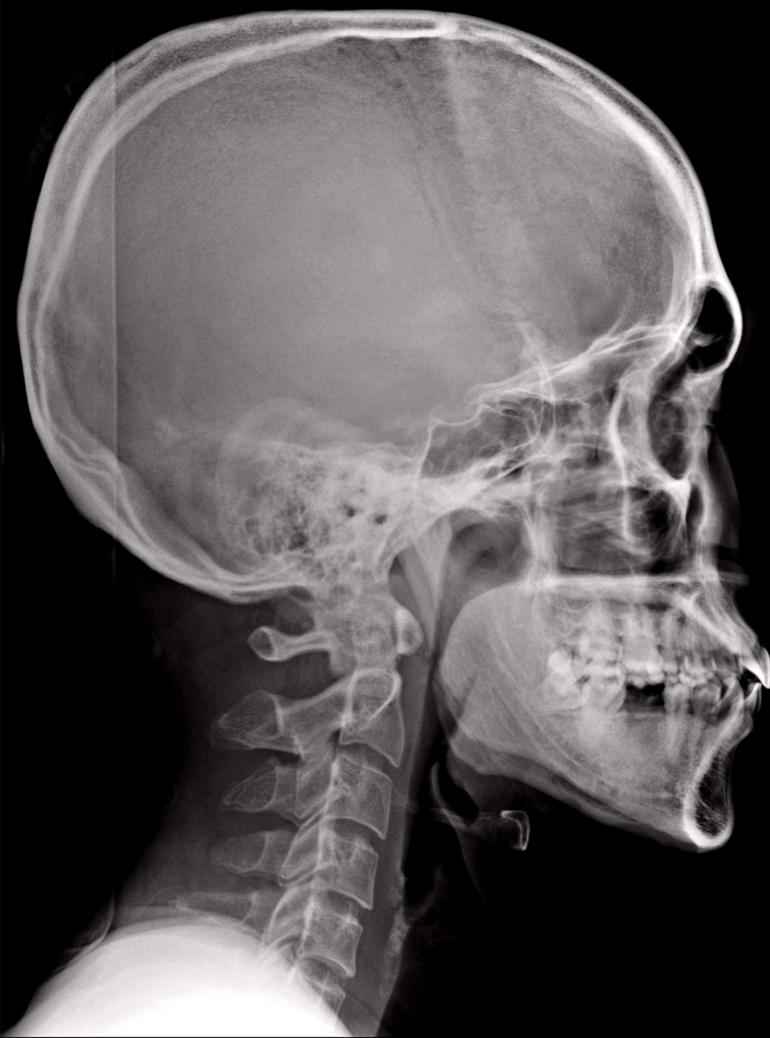

Panoramic view



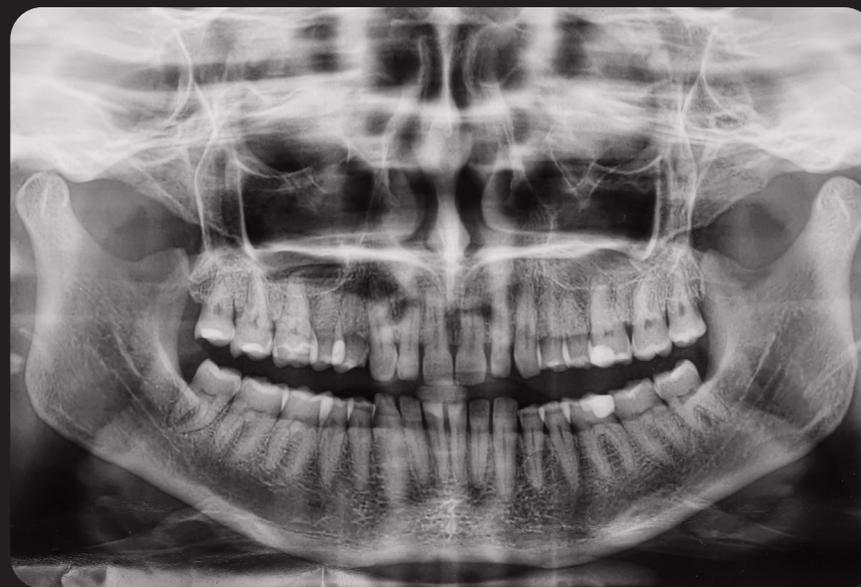

## Extra-oral photographs

Frontal view



Frontal view with smile



Profile view

Three-quarter view



# Intra-oral photographs

Right



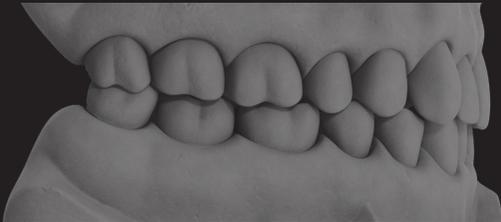

Occlusal view



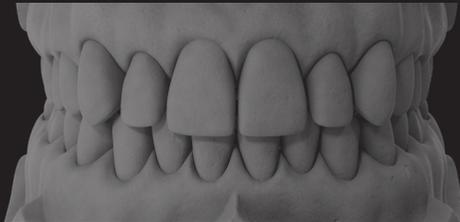

Left



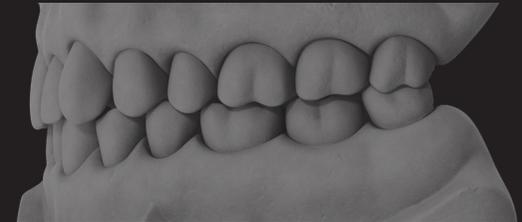

Maxillary arch



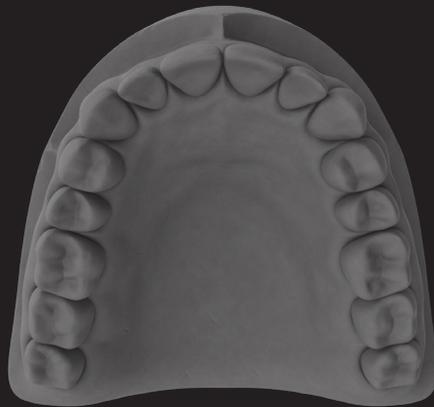

Mandibular arch



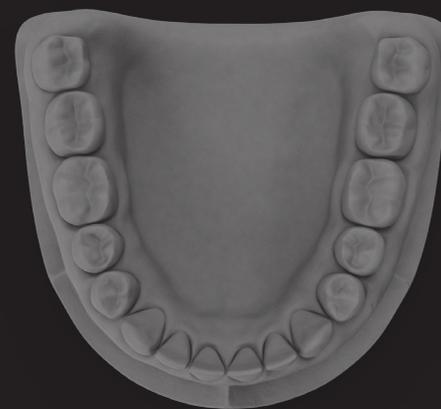

*Real* Nigner